

C7 – Circulatory System

CAUTION: Model is not in complete anatomical position!!!



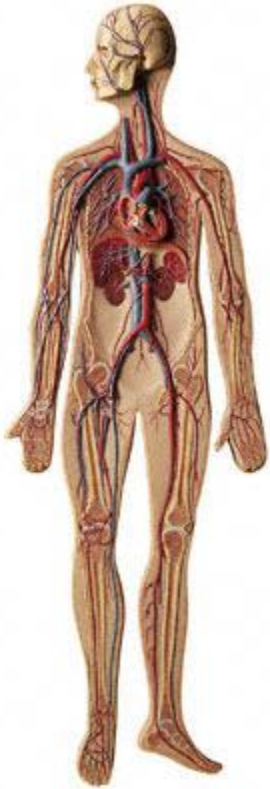

- I. left auricle
- II. left ventricle
- III. right auricle
- IV. right ventricle

- 1. aorta
- 2. ascending aorta

- 3. arch of aorta
- 4. descending aorta
- 5. thoracic aorta
- 6. abdominal aorta
- 7. common carotid artery
- 8. internal carotid artery
- 9. external carotid artery
- 10. superficial mandibular artery
- 11. superficial facial artery
- 12. posterior occipital artery
- 13. superficial temporal artery
- 14. superior orbital artery
- 15. frontal artery
- 16. subclavian artery
- 17. axillary artery
- 18. radial artery
- 19. ulnar artery
- 20. interosseous artery
- 21. digital arteries
- 22. intercostal artery
- 23. hepatic artery
- 24. gastric artery
- 25. splenic artery
- 26. superior peritoneal artery
- 27. renal arteries
- 28. spermatic arteries
- 29. sacral artery
- 30. common iliac artery
- 31. pelvic artery
- 32. inferior gluteal artery
- 33. femoral artery
- 34. pubic artery
- 35. deep femoral artery
- 36. superficial femoral artery
- 37. superficial internal articular artery
- 38. superficial external articular artery
- 39. articular plexus
- 40. popliteal artery
- 41. posterior tibial artery
- 42. anterior tibial artery
- 43. interosseous artery
- 44. dorsalis pedis artery
- 45. plantar arch and branches
- 46. plantar plexus
- a. superior vena cava
- b. inferior vena cava
- c. portal vein
- d. pulmonary arteries
- e. pulmonary veins
- f. tricuspid valve
- g. bicuspid or mitral valve