

D5 – Transverse Abdomen



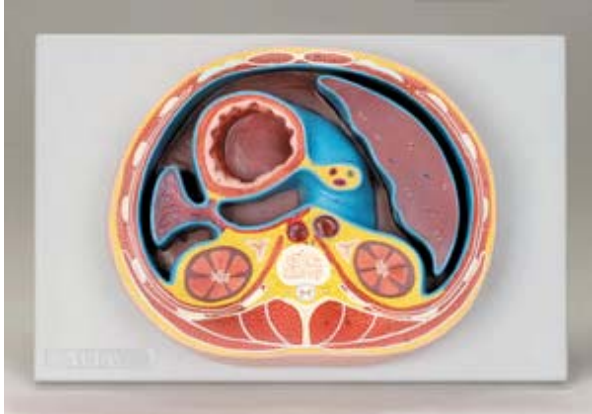

1. body of T12 vertebra
2. abdominal aorta
3. inferior vena cava
4. splenic artery
5. short gastric artery
6. stomach
7. spleen
8. liver
9. left kidney
10. left adrenal gland
11. lesser omentum
12. hepatic portal vein
13. hepatic artery proper
14. common bile duct
15. omental foramen
16. omental bursa (lesser sac)
17. celiac ganglia
18. right crus of diaphragm
19. azygos vein
20. thoracic duct
21. right sympathetic trunk
22. spinalis muscle
23. longissimus muscle
24. iliocostalis muscle
25. latissimus dorsi muscle
26. serratus anterior muscle
27. external oblique muscle
28. rectus abdominis muscle
29. gastrosplenic ligament
30. splenorenal ligament