

J3 - Knee joint (lateral view)

quadriceps
femoris tendon

femur

femoropatellar
joint

patellar
ligament

medial collateral
ligament (tibial
collateral ligament)

fibia



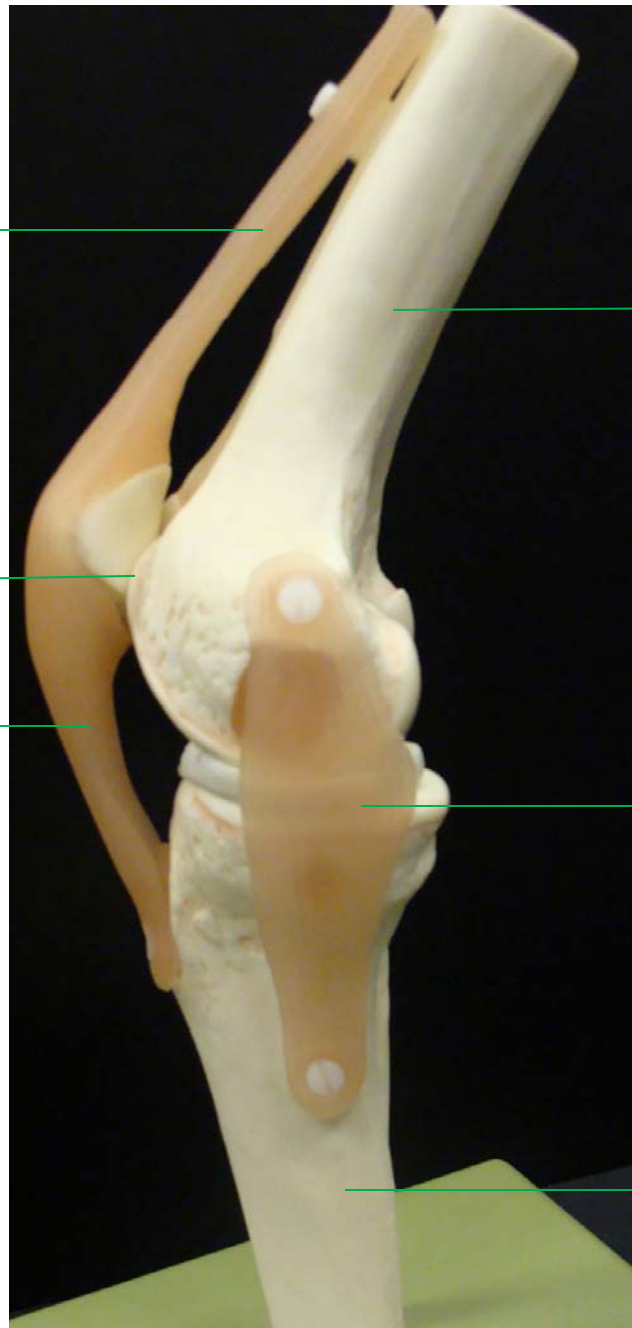

J3 – Knee Joint

(anterior view with the tendon of the quadriceps femoris and the patella pulled down)



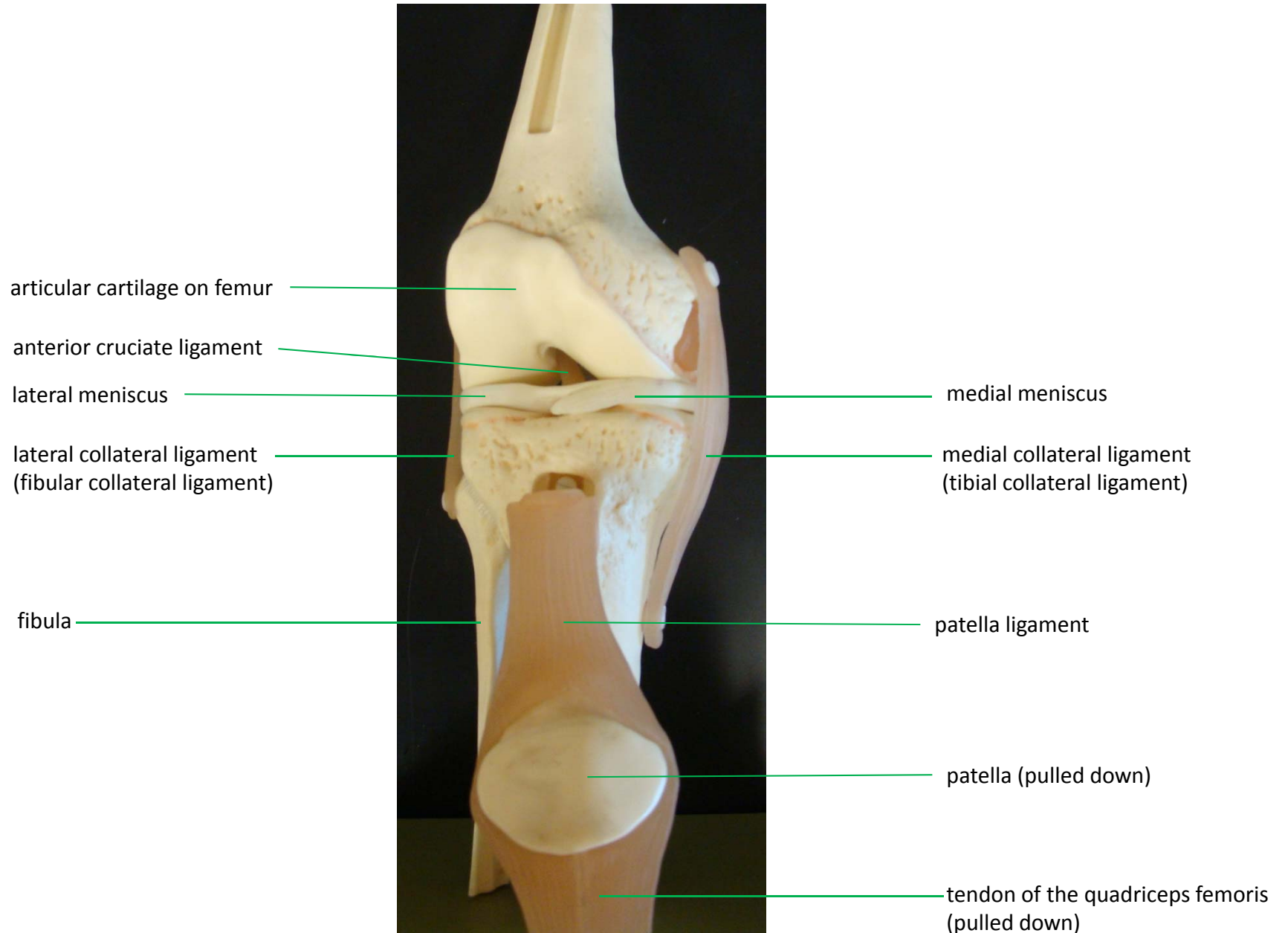

J3 - Knee Joint (posterior view)

