

N8 – Cerebrospinal Fluid Circulation



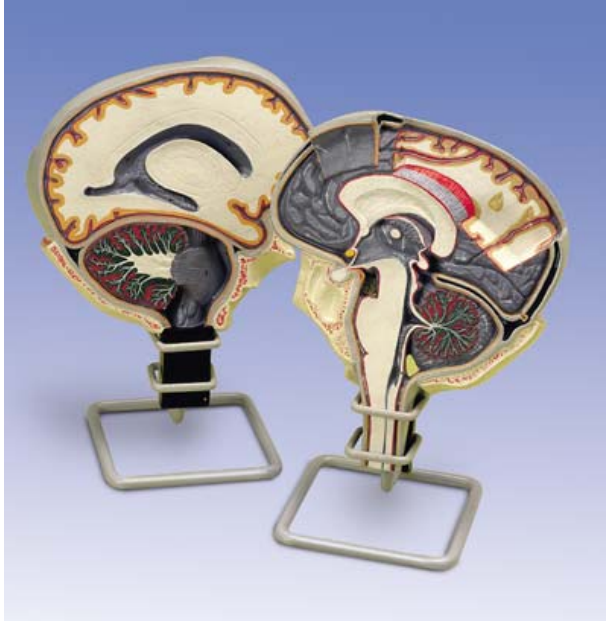

Red	cut edge of pia mater
Mauve	surface covered by cerebrospinal fluid
Pink	cut edges of arachnoid
Grey	dura mater
Blue	venous sinous

Arrows indicate direction of flow