

# Rep 9 – Four Month Fetus



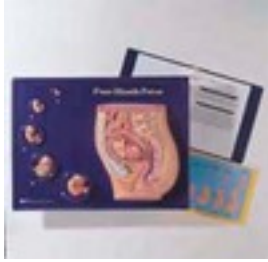

- A. embryo at six weeks
  - B. fetus at eight weeks
  - C. fetus at 10 weeks
  - D. fetus at 12 weeks
  - E. fetus at 14 weeks
  - F. fetus at 16 weeks
- 
- 1. gravid uterus (mid-line sagittal section)
  - 2. cervix or neck of uterus (section)
  - 3. amnion (section) or “gab of water”
  - 4. placenta (section)
  - 5. umbilical cord
  - 6. vagina
  - 7. vaginal orifice
  - 8. labia minus
  - 9. labia majus
  - 10. urinary bladder
  - 11. urethra
  - 12. pubic symphysis
  - 13. fornix of the vagina
  - 14. sigmoid colon
  - 15. rectum
  - 16. anus
  - 17. descending colon
  - 18. ileum
  - 19. mesentery
  - 20. linea alba
  - 21. fifth lumbar vertebra
  - 22. sacrum
  - 23. coccyx bone
  - 24. cauda equine (sacral nerve bundle)
  - 25. clitoris