

## RES2 – Larynx



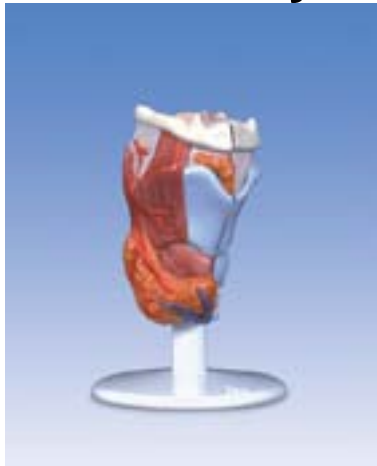

1. pyramid of thyroid
2. thyroid gland
3. inferior thyroid vein
4. anterior glandular branch of superior thyroid artery
5. cricothyroid muscle
6. thyrohyoideus muscle
7. superior laryngeal artery
8. superior laryngeal nerve
9. transverse arytenoid muscle
10. cricoarytenoideus posterior muscle
11. oblique arytenoid muscle
12. arytenoid (arytenoid cartilage)
13. hyoepiglottic ligament
14. epiglottic cartilage
15. preepiglottic fat pad
16. laryngeal ventricle
17. lesser horn of hyoid bone
18. greater horn of hyoid bone
19. lateral thyrohyoid ligament
20. triticeal cartilage
21. superior horn of thyroid
22. inferior horn of thyroid
23. tracheal cartilages
24. cricotracheal ligament
25. cricoid cartilage (annular cartilage)
26. mediate cricothyroid ligament
27. thyroid cartilage
28. superior thyroid notch
29. thyroid membrane
30. hyoid bone



