SS8 – Auditory Ossicles



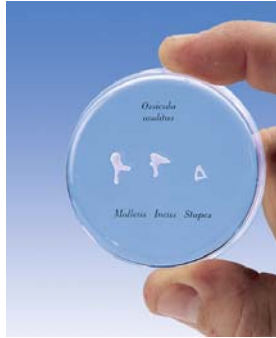

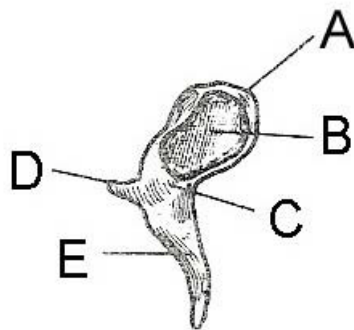

Left Malleus

Left Malleus (from behind)

- A. Head
- B. Facet for incus
- C. Neck
- D. Lateral Process
- E. Manubrium



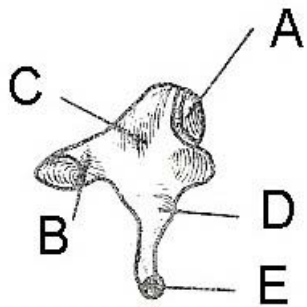

Left Incus

Left Incus (from within)

- A. Facut for malleus
- B. Short crus
- C. Body
- D. Long crus
- E. Lenticular process



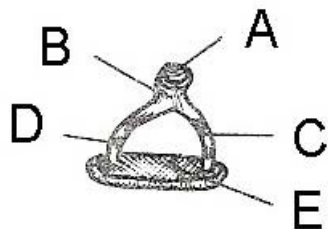

Left Stapes

Left Stapes

- A. Head
- B. Neck
- C. Anterior crus
- D. Posterior crus
- E. Base